

Anterior Open Bite with Midline Diastema **Amal H Abuaffan**

Received: May 06, 2016; Accepted: May 09, 2016; Published: May 11, 2016

Faculty of Dentistry, University of Khartoum, Sudan

Image Case:

- Female with anterior open bite 10 mm.
- Midline diastema 3 mm.
- Extracted both lower first molar.
- Heavy amalgam restoration in the posterior teeth

Corresponding author: Amal H Abuaffan

✉ amalabuaffan@yahoo.com

Faculty of Dentistry, University of Khartoum, Sudan

Tel: 249 91 296 1526

Citation: Abuaffan AH. Anterior Open Bite with Midline Diastema. Ann Clin Lab Res. 2016, 4:2.



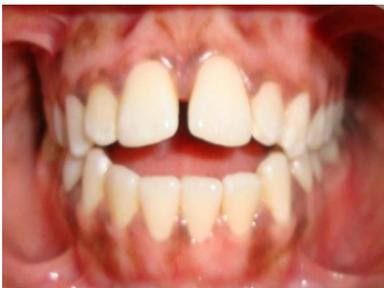

Figure 1 Frontal view.



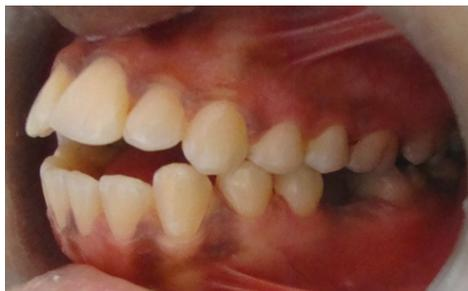

Figure 2 Left side.



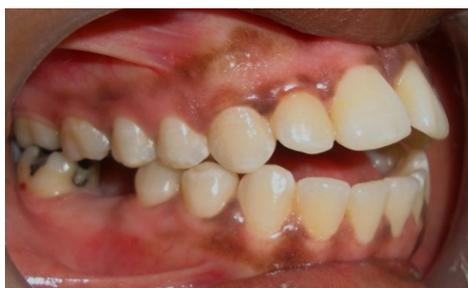

Figure 3 Right side.



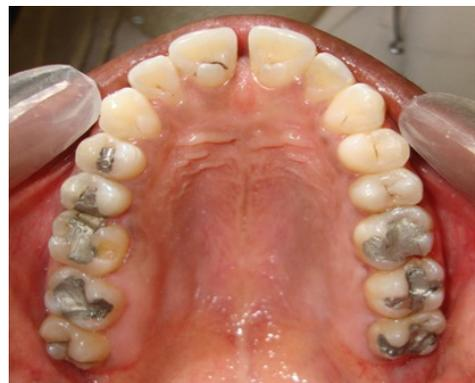

Figure 4 Upper jaw.



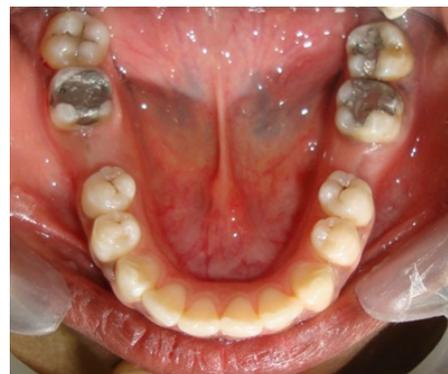

Figure 5 Lower jaw.