**ARCHIVES OF MEDICINE** 

2015

Vol. 7 No. 3:2

## Renal Cell Carcinoma Extending through Inferior Vena Cava into Right Atrium Removed with Cardiopulmonary Bypass Support

### **Case Report**

A 68 year old man presented with the complain of painless, gross haematuria since past 1 month. His medical history was remarkable for presence hypertension and Type 2 diabetes mellitus. He had a history of smoking for 10 years with complete abstinence from smoking for last 6 months. He underwent a detailed pre-anaesthetic checkup. A blood haemogram revealed normocytic hypochromic anaemia with a haemoglobin level of 10 gm/dl. Biochemical parameters were significant for a creatinine level of 1.9 mg/dl. Ultrasonography of whole abdomen showed a 3 x 2.3 cm space occupying lesion in the left renal mid-pelvic region with evidence of hypoechoic lesion seen in left renal vein extending to inferior vena cava. Magnetic resonance images confirmed the presence of a mass in lower pole of left kidney with nodular component measuring 3.4 x 2.6 x 2.1 cm. The medial aspect of the mass was ill-defined. Almost entire length of the vena cava was involved sparing proximal pre-hepatic part and extending to the site of drainage into right atrium. There were no enlarged lymph nodes and the vena caval wall was free. A transthoracic echocardiogram showed tumour infiltration in inferior vena cava and thrombus protruding into right atrium (Figures 1 and 2). Biventricular function was good and there was no evidence of tricuspid regurgitation, pulmonary arterial hypertension or pericardial effusion. All the cardiac valves had normal morphology and function.

## **Management of the Case**

A radial arterial cannula was placed in the left hand for continuous invasive blood pressure monitoring before induction of anaesthesia. Intravenous midazolam was given at dose of 0.05 mg/kg for anxiolysis. Co-induction was done using fentanyl at a dose of 5  $\mu$ /kg and titrated doses of thiopentone sodium. The end point of anaesthetic induction was the loss of eyelash reflex. After an uneventful endotracheal intubation, a central venous catheter was placed in right internal jugular vein under ultrasound guidance. Care was taken not to insert the guide wire beyond 15 cm and the catheter was fixed on the skin at a distance of 13 cm. A rooftop incision was given for exposure of left kidney and its vascular pedicles and the inferior vena cava. The arteries to the left renal moiety were carefully dissected in cranial to caudal manner and tied off. The main renal vein and tumour thrombus were transected at the level of inferior vena cava and left ureter was identified. A left sided radical nephrectomy was done. A

#### Anusua Banerjee, Sandeep Kumar Kar, Chaitali Sen Dasgupta, Anupam Goswami

Cardiac Anesthesiology, Institute of Postgraduate Medical Education and Research, Kolkata, India

**Corresponding Author:** Dr Sandeep Kumar Kar, Assistant Professor

Department of Cardiac Anaesthesiology Institute of Postgraduate Medical Education and Research, Kolkata, India

sndpkar@yahoo.co.in

right thoracotomy was done at the level of fourth intercostal space for exposure of right atrium. Systemic heparinisation was done using unfractionated heparin in a dose of 4 mg/kg to reach an activated clotted time of more than 480 seconds. Superior vena caval cannulation was done using 28 french venous cannula and inferior vena caval cannulation was done beyond the level of palpable thrombus with 32 french venous cannula. Cardiopulmonary bypass was instituted and core temperature was maintained between 32-34°C. Aortic cross clamping was not done as the tumour mass did not extend into right ventricle and there were no other associated intra-cardiac shunt defects. The right atrium was opened, thrombectomy was done and tumour removed. Blood returning into the right atrium was sucked out with a sucker and discarded to avoid tumor embolization. The tumor was dissected away from the endothelium of the inferior vena cava upto its distal extension. An inferior vena caval reconstruction was done and the right atrium was closed. After de-airing of the heart, weaning from cardiopulmonary bypass was accomplished. Protamine was administered to neutralize residual heparin and de-cannulation was done. After meticulous surgical hemostasis the chest and abdomen were closed in layers with respective drain in-situ. The perioperative period was uneventful and the patient was discharged on 7th postoperative day (Figure 3).

# Discussion of Problems Encountered in the Case

Prognosis of renal cell carcinoma depends upon a number of

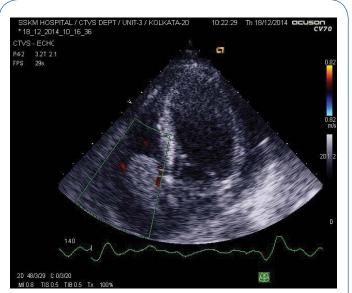

**Figure 1.** Transthoracic echocardiography showing tumour thrombus protruding from right atrium into right ventricle through tricuspid valve on apical four chamber view.

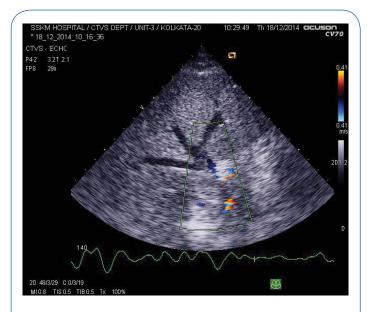

**Figure 2.** Transthoracic echocardiography image showing dilated hepatic veins and tumour completely obstructing junction of IVC and right atrium.

factors such as local infiltration of perinephric tissue, lymph node involvement, distant metastases, the pathological stage of the renal cell carcinoma and the presence of vena cava side wall invasion [1]. For tumours extending into intra-cardiac structures, a holistic approach is required involving radiologist, anaesthesiologist, urologist and cardiothoracic surgeon. The use of cardiopulmonary bypass is required for safe and complete excision of renal cell carcinoma extending to the intracardiac structures [2]. Some authors have demonstrated lesser intraoperative complication rates when cardiopulmonary bypass was used for level III (retrohepatic intracaval) tumour excision [3].

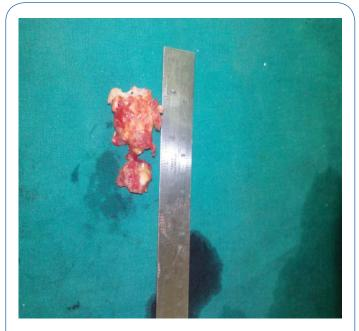

Figure 3. Tumour thrombus after surgical excision.

Controversy exists regarding whether to use deep hypothermic circulatory arrest (DHCA) or to perform the surgery on beating heart. Deep hypothermic circulatory arrest (DHCA) is not usually required unless the tumor thrombus is invading the caval wall or reaches the right ventricle [4]. Deep hypothermic circulatory arrest provides a bloodless surgical field, which minimizes the risk of tumor fragmentation, reduces risk of cellular spreading and subsequent pulmonary embolization and avoids severe haemorrhage from intra and suprahepatic veins. But the use of deep hypothermic circulatory arrest increases the potential for surgical complications like an extended bypass time as a result of rewarming, postoperative bleeding and coagulopathy, and increased neurologic risk [5]. The patients with tumour thrombus obstructing inferior vena cava have extensive venous collaterals. The patients also undergo substantial retroperitoneal dissection for tumour excision. Perioperative coagulopathy in these patients can be life-threatening [6].

Patients with malignancy are at an increased risk of thrombotic complications manifested either as deep venous thrombosis or pulmonary thromboembolism. Prophylactic use of newer anticoagulants such as bemiparin may show promising results in these group of patients for preventing these life- threatening complications [7]. Bemiparin is a second generation low molecular weight heparin (LMWH) with an excellent pharmacological profile. It has the lowest molecular weight, the longest half-life and the highest anti-Factor Xa/anti-Factor IIa activity ratio. It is safe for use in special group of patients such as children, elderly, those with renal impairment and congestive heart failure [8-11]. However, there are no current recommendations for its use in patients with malignancy probably due to paucity of data.

## Conclusion

For safe excision of renal cell carcinoma extending into the right atrium, cardiopulmonary bypass is required. This allows

for safe and complete excision of tumour without producing any haemodynamic compromise. Deep hypothermic circulatory arrest has many detrimental effects. In this case its need was obviated because the tumour thrombus did not extend into right ventricle and did not invade inferior vena caval wall.

## References

- 1. Interact CardioVasc Thorac Surg. 2004; 3: 395-397.
- 2. Chiappini, B., Savini, C., Marinelli, G., Suarez, S.M., Di Eusanio, M., et al. Cavoatrial tumor thrombus: single-stage surgical approach with profound hypothermia and circulatory arrest, including a review of the literature. J Thorac Cardiovasc Surg 2002; 124: 684-688.
- Welz, A., Schmeller, N., Schmitz, C., Reichart, B., Hofstetter, A. Resection of hypernephromas with vena caval or right atrial tumor extension using extracorporal circulation and deep hypothermic circulatory arrest: a multidisciplinary approach. Eur J Cardiothorac Surg 1997; 12: 127-132.
- 4. Nesbitt, J.C., Soltero, E.R., Dinney, C.P., Walsh, G.L., Schrump, D.S., et al. Surgical management of renal cell carcinoma with inferior vena cava tumor thrombus. Ann Thorac Surg 1997; 63: 1592-1600.
- Schimmer, C., Hillig, F., Riedmiller, H., Elert, O. Surgical treatment of renal cell carcinoma with intravascular extension. Interact Cardiovasc Thorac Surg 2004; 3: 395-397.
- 6. Ciccone, M.M., Cortese, F., Corbo, F., Corrales, N.E., Al-Momen, A.K.,

et al. Bemiparin, an effective and safe low molecular weight heparin: a review. Vascul Pharmacol 2014; 62: 32-37.

- Greene, G.F., Bissada, N.K., Madi, R. Renal cell carcinoma with caval thrombus extending to the right atrium in a horseshoe kidney: a unique surgical challenge. Can Urol Assoc J 2009; 3: E55-57.
- Glazer, A.A., Novick, A.C. Long-term followup after surgical treatment for renal cell carcinoma extending into the right atrium. J Urol 1996; 155: 448-450.
- Hermanek, P., Schrott, K.M. Evaluation of the new tumor, nodes and metastases classification of renal cell carcinoma. J Urol 1990; 144: 238-241.
- Babu, S.C., Mianoni, T., Shah, P.M., Goyal, A., Choudhury, M., et al. Malignant renal tumor with extension to the inferior vena cava. Am J Surg 1998; 176: 137-139.
- 11. Chatterjee, T., Muller, M.F., Carrel, T., Kaufmann, U., Meier, B. Images in cardiovascular medicine. Renal cell carcinoma with tumor thrombus extending through the inferior vena cava into the right cardiac cavities. Circulation 1997; 96: 2729-2730.