iMedPub Journals www.imedpub.com

DOI: 10.21767/2254-6081.100193

Archives in Cancer Research ISSN 2254-6081 2019

Vol.7 No.1:4

Crucial Role of Curcumin, Piperine and Taurine on Immunological Criteria in Hepatocellular Carcinoma Patients

Abstract

Introduction: Hepatocellular carcinoma is the fifth most common cancer worldwide. The majority of HCC patients are diagnosed at advanced stage, and curative therapeutic options for HCC are very limited. Therefore, searching for additional therapy is strongly recommended. It has been shown that, curcumin and taurine revealed therapeutic role against hepatocarcinoma cells propagated *ex-vivo* and *in vivo* using experimental animal model in addition to piperine was found to increase the absorption and the bioavailability of curcumin.

Patients and methods: Mononuclear leukocytes (MNLs) and serum were obtained from HCC patients (N=15) before and after treatment with 4 g curcumin mixed with 0.02 gm piperine and 0.5 gm taurine taken daily for three weeks, and six weeks compared to untreated healthy control (N=30). Sera Cytokines levels and immunophenotypic characterization of MNL were determined. Clinical data for the patients were also performed.

Results: Regarding, cytokine evaluation in sera of the patient's post-treatment did show that, IL-10 was significant decrease, on contrary there was significant increase in IFN- γ level. On contrast, levels of IL-6, IL-8, TNF- α , and TGF- α did not show significant difference compared to baseline (before treatment). As for immunophentyping of MNL of the patients under investigation; there were highly significant differences in CD4+%, CD8+%, CD4+CD25+%, and CD8+CD25+% after treatment compared to baseline (untreated patients).

Conclusion: Curcumin, piperine and taurine open novel avenue as promising therapeutic natural derived agents in treatment of patients suffering from hepatocellular Carcinoma.

Keywords: HCC; Curcumin; Piperine; Taurine; Cytokines; Immunophentyping

Received: March 10, 2019; Accepted: March 20, 2019; Published: March 25, 2019

Introduction

Hepatocellular carcinoma (HCC) is considered to have a high mortality rate among malignancies [1]. Therapeutic options for HCC patients are limited. Conventional therapies as resection, liver transplantation, and loco- regional treatment are utilized to treat patients at early stages. So additional therapies are needed for HCC patients. Therefore, immunotherapy could be effective additional therapy for different types of malignancies such as HCC patients particularly those do not respond to Conventional therapy [2]. HCC has an immunological characteristic and has

Abdeen SH¹, El-Houseini ME²*, Kashwaa F², El-Sherbiny M³, Ezz-Al AM⁴, Kamel M⁵, Abd El-Hameed O⁶ and Salah A^{1,7}

- 1 Faculty of Science, Zoology Department, Mansoura University, Mansoura, Egypt
- 2 Cancer Biology Department, National Cancer Institute, Cairo University, Cairo, Egypt
- 3 Faculty of Medicine, Oncology Department, Beni Suef University, Beni Suef, Egypt
- 4 Internal Medicine Department, National Hepatology and Tropical Medicine Research Institute, Cairo, Egypt
- 5 Clinical Pathology Department, National Cancer Institute, Cairo University, Cairo, Egypt
- 6 Biomedical Department, Shorouk Academy, Cairo, Egypt
- 7 Research Unit, National Institute of Diabetes and Endocrinology, General Organization for Teaching Hospitals and Institutes, Egypt

*Corresponding author: El-Houseini ME

motowa_matter@yahoo.com

Professor of Medical Biochemistry, Cancer Biology Department, National Cancer Institute, Cairo University, Cairo, Egypt.

Tel: +201112139714

Citation: Abdeen SH, El-Houseini ME, Kashwaa F, El-Sherbiny M, Ezz-Al AM, et al. (2019) Crucial Role of Curcumin, Piperine and Taurine on Immunological Criteria in Hepatocellular Carcinoma Patients. Arch Can Res Vol.7 No.1:04 several immunologic mechanisms as evasion of immune response, immunosuppressive environment, and T cell exhaustion which plays a role to promote HCC development and progression [3]. The previous studies focused on the role of immune system in HCC [1].

Curcumin [1, 7-bis-(4-hydroxy-3-methoxyphenyl)-1, 6-heptadiene 3, 5dione] is a natural polyphenolic yellow colored compound isolated from the rhizome of Curcuma longa [4]. Curcumin has various activities such as ant- inflammatory, anti-mutagenic, anti-diabetic, wound healing, radio-protective, antioxidant, immunomodulation and anticarcinogenic [5]. Curcumin has also anticancer effect in various types of cancers including HCC. It inhibits the proliferation of HCC cells and enhances antitumor effect of certain traditional chemotherapeutic and molecular target drugs [6].

On the other hand, piperine is a major component of piper species. It is enhancing the serum concentration and bioavailability of curcumin [7]. Piperine listed by FDA as a safe agent to be used without side effect [8]. It has a chemopreventive, antioxidant, anticarcinogenic, immunomodulatory and hepatoprotective effect [9].

In addition, taurine (2-aminoethylsulphonic acid) is a semiessential amino acid derivative with high concentration in mammalian cells and plasma. It is presented in neutrophilic granulocytes, lymphocytes and monocytes [10]. Taurine is also involved in cytoprotection and maintaining homeostasis of cells involved in acute and chronic inflammatory and oxidative stress [11,12]. It inhibits tumor proliferation by inhibiting tumor markers, enhancement the antioxidant effect, inducing tumor cell apoptosis [13].

Patients and Methods

Fifteen patients with HCC (12male, and 3 females, age (58.66 ± 5.53)), and thirty healthy control (23 male, and 7 female age (52.5 \pm 9.35)) were enrolled in this study. The patients admitted to HCC unit of National Hepatology and Tropical Medicine Research Institute (NHTMRI) in the period from 2013 to 2014. This study was approved by ethical committee 2013- NHTMRI- Cairo-Egypt. The patients were treated orally with 4 gram of curcumin containing 0.020 g piperine every day. The products (curcumin and piperine) were produced by (Phytochem science- China) and 0.5 gram of taurine once a day. The latter was produced by (Puritan" pride, INC. Holbrook, NY. 11741 USA). The patients were treated for six weeks. Blood were collected in plane tube for serum separation and EDTA tube for mononuclear leukocytes cells (MNLs) for patients before treatment, as well as after three and six weeks of treatment compared to untreated healthy control. IL- 10 (Boster, USA, and Catalog Number: EK0416), IL-6 (Boster, USA, and Catalog Number: EK0410), IL- 8 (assay pro, Catalog No. El1008-1), TNF- α (Boster, USA, and Catalog Number: EK0525), IFN- γ (Boster, USA, and Catalog Number: EK0373), and TGF- α (Boster, USA, and Catalog Number: EK0511) were measured according to manufacture instruction.

Cell isolation and flow cytometry

Peripheral blood mononuclear cells were isolated by Ficoll histopaque 1.077(Biowest, South America) density gradient centrifugation. Flow cytometry were performed by anti-human CD4 and CD8 PE cocktail reagent (eBioscience, Inc), and antihuman CD25 (Beckman coulter, Inc) were performed.

Data analysis

The data were presented as Mean \pm SD, the student t test or X2 tests were performed using the Graph pad prism software version 5.00 (Graph pad software) to compare two groups, and kruskalwallis (Mann- Whitney U test) if more than two groups. p-value<0.05 was set as significant criteria.

Results

Characteristic of Patients

The HCC patients enrolled in the study had ages range from (35-65) with mean \pm SD equal to (58.66 \pm 5.53), the male to female ratio was 4: 1, 80% were male (n=12), while 20% were female (3). About 100% of patients were found to be HCV- positive, 93% of patients no ascites found, and 100% no encephalopathy. Also about 100% of patients were child B as shown in **Table 1**.

Immunological profile of HCC patients before treatment compared to healthy control

The sera levels of IL- 10, IL- 6, IL-8, and TGF- α in HCC patients before treatment (base line) were highly significant elevated compared to untreated healthy control (p<0.0001) as shown in **Table 2.** Also, TNF- α level showed a significant elevation (p<0.05) as shown in **Table 2**. On contrary, IFN- γ level was a highly significant decrease in base line of HCC patient compared to healthy control persons (p<0.0001) **Table 2**.

Age (Years)	(35-65)			
(mean ± SD)	58.66 ± 5.53			
Sex, No. (%) male/female	12 (80%)/3 (20%)			
Etiology, No. (%)				
HCVª	15 (100%)			
HBV ^b	0 (0%)			
other	0 (0%)			
Ascites, No. (%)				
None	14 (93%)			
Mild moderate	1 (7%)			
Sever				
Hepatic encephalopathy				
None	15 (100%)			
AFP ^c				
>200	8 (53%)			
<200	7 (47%)			
Barcelona Clinic Liver Cancer (BCLC) staging system				
Child B	15 (100%)			
a: Hepatitis C virus, b: Hepatitis B virus, c: A	Alpha fetoprotein			

 Table 1 Baseline characteristics of HCC patients.

Effect of curcumin (C), piperine (P) and taurine (T) on immunological profile of HCC patients

A highly significant decrease of IL- 10 (p<0.001) in HCC patients after treatment with CPT for six weeks was shown in **Table 3**. While there were non-significant differences in IL- 6, IL- 8, TNF- α , and TGF- α levels (p>0.05) due to treatments with the previous mentioned agents compared to pre- treatment patients as base line as shown in **Table 3**. On contrary, IFN- γ level was highly elevated after 3 and 6 weeks of the treatments compared to untreated (base line) patients as shown in **Table 3**.

Immunophentyping profile of mononuclear leukocytes (MNLs) in HCC patients compared to healthy control

CD4+ % and CD8+ % of MNLs in HCC patients before treatments with CPT (Base Line) showed highly significant decrease (p<0.0001) compared to healthy control as shown in **Table 4.** On contrary, CD4+ CD25+ % and CD8+ CD25+ % in previous mention patients showed highly significant increase (p<0.0001) as shown in **Table 4.** Flow cytometric analysis of CD4+, CD8+ and their sub-

Table 2 Immunological criteria levels in HCC patients before treatment compared to healthy control.

Parameters	Healthy control (n=30)	HCC patients Before treatment (n=15)	p-value
IL- 10	19.11 ± 3.48	34.77 ± 10.92	<0.0001***
IL- 6	1.96 ± 0.87	12.96 ± 6.37	<0.0001***
IL- 8	16.36 ± 4.82	75.0 ± 44.0	<0.0001***
TNF- α	77.32 ± 18.1	189.40 ± 161.63	<0.05*
IFN-γ	88.43 ± 16.1	63.31 ± 23.07	<0.0001**
TGF- α	34.39 ± 15.76	49.31 ± 15.99	<0.0001***
Results represented as mean ± SD. *: p-value<0.05. **: p-value<0.001.			

***: p-value<0.001.

populations in base line HCC patients in comparison with healthy control were clearly shown in **Figure 1.**

Effect of Curcumin (C), piperine (P) and taurine (T) on immunophentyping profile

CD4+ % and CD8+ % were highly significant increase (p<0.0001, and p<0.001 in HCC patients' post- treatment for three and six weeks with CPT respectively compared to untreated patients as shown in **Table 5.** While, CD4+ CD25+ % was significantly decrease (p<0.01) in the previous mentioned patients as shown in **Table 5.** In case of CD8+ CD25+ %, there was a highly significant decrease (p<0.0001) in HCC treated patients for the previous mentioned periods as shown in **Table 5.** Flow cytometric analysis of CD4+, CD8+ and their subpopulations in patients with HCC treated with CPT for 3 and 6 weeks in comparison with untreated HCC patients were shown in **Figure 2**.

Discussion

HCC is most common malignant disease worldwide with limited therapeutic option [14]. The therapeutic strategy for HCC is limited to liver surgery and transplantation but recurrence is common, therefore it is necessary to search for novel therapeutic model and additional therapy against HCC [15].

Our results; regarding the immunological criteria in HCC patient before treatment (base line) showed high significant elevation of cytokines such as IL- 10, IL- 6, IL- 8, and TGF- α , and TNF- α . While IFN- γ level was highly significant decrease, which is consistent with results of the previous studies which showed that IL- 10 is highly expressed in HCC tumors compared to healthy control and that increase was correlated with progression and a worse of disease [16], Also, It has been shown that IL- 6 is essential for HCC cells growing and gain the ability to release in HCC patients serum [17].

Table 3 Immunological criteria levels in HCC patients before and after three and six weeks of treatment.

HCC patients (n= 15)				
Parameters	Before treatment (base line)	After three weeks	After six weeks	p-value
IL- 10	34.77 ± 10.92	32.03 ± 6.2	24.06 ± 5.9 ^{b*}	<0.001*
IL- 6	12.96 ± 6.37	13.29 ± 7.69	15.94 ± 9.13	NS
IL- 8	75.0 ± 44.0	73.8 ± 48.16	82.2 ± 57.1	NS
TNF- α	189.40 ± 161.63	117.0 ± 49.94	121.5 ± 36.39	NS
IFN-γ	63.31 ± 23.07	96.85 ± 33.91 ^{a**}	98.71 ± 29.44 ^{b***}	<0.001*
TGF- α	49.31 ± 15.99	48.53 ± 12.57	39.84 ± 12.58 ^{c*}	NS

Results represented as mean ± SD, *: p-value<0.05, **: p-value<0.001, ***: p-value<0.0001, a: comparison between before and after treatment with CPT for three weeks, b: comparison between before and after treatment for six weeks, C: comparison between three and six weeks of treatment with CPT.

Table 4 Immunophenotyping profile in HCC patients before treatment compared to healthy control.

Percentage of lymphocyte subpopulation	Healthy control (n=30)	HCC patients Before treatment (n=15)	p-value
CD4+ %	50.33 ± 5.10	42.4 ± 2.69	<0.0001***
CD8+ %	30.1 ± 2.48	24.5 ± 3.66	<0.0001***
CD4+ CD25+ %	5.18 ± 2.43	10.74 ± 5.50	<0.0001***
CD8+ CD25+ %	1.24 ± 0.56	8.99 ± 4.81	<0.0001***
Results represented as mean ± SD, *: p-value <	<pre>0.05, **: p-value<0.001, ***: p</pre>	-value<0.0001.	

© Under License of Creative Commons Attribution 3.0 License

Archives in Cancer Research ISSN 2254-6081

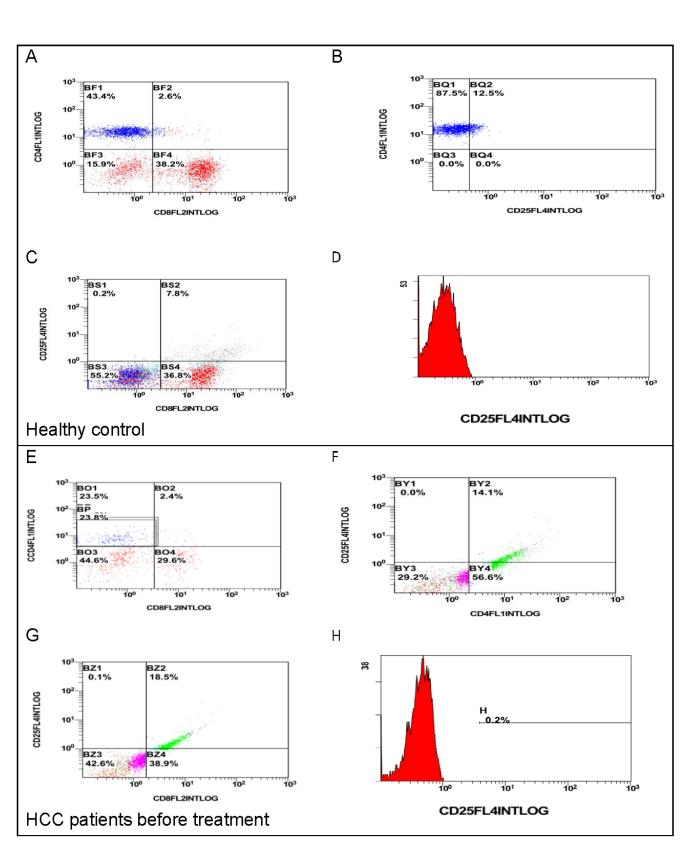

Figure 1 Flow cytometry analysis for phenotypic characterization of healthy control (A, B, C and D) compared to HCC patients before treatment (E, F, G and H).

Archives in Cancer Research ISSN 2254-6081 **2019** Vol.7 No.1:4

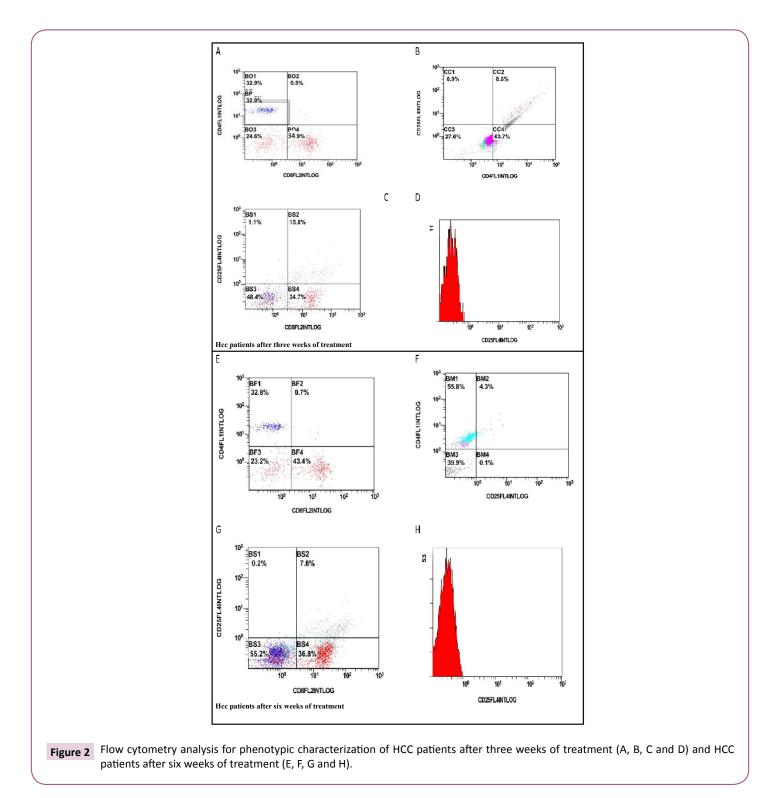

Moreover, our results supported also with the previous studies revealing increase in IL- 8 expression associated with tumor growth and survival, tumor cell migration, and increased angiogenesis [18].

It was demonstrated that TNF- α is involved in promoting invasion, angiogenesis, and metastasis [19], The previous study showed also that, the over expression of TGF- α was closely correlated to the development and progression of HCC patients [20].

Regarding the immunophenotyping profile; our results showed

© Under License of Creative Commons Attribution 3.0 License

that; CD4+ % and CD8+ % were significant decrease in untreated HCC patients (Base Line). In comparison with normal healthy persons. Meanwhile a highly significant elevation of CD4+ and CD8+ was achieved after treatment. On contrary, CD4+ CD25+ % and CD8+ CD25+ % were highly significant decrease. The previous studies agreed with our study reporting that; in HCC patients CD4+ and CD8+T cells increase in early stages of the disease and exhausted as disease progressed [21], also our results was supported by what has been shown that, regulatory T cells (CD4+CD25+) inhibit the stimulated CD8+Tcells their

HCC patients (n= 15)				
Percentage of lymphocyte subpopulation	Before treatment (Base Line)	After three weeks of Treatment	after six weeks of Treatment	p-value
CD4+ %	42.4 ± 2.69	49.6 ± 4.27 ^{a**}	$50.9 \pm 4.99^{b^{***}}$	<0.0001***
CD8+ %	24.5 ± 3.66	33.3 ± 5.1 ^{a*}	30.1 ± 5.25 ^{b*}	<0.001**
CD4+ CD25+ %	10.74 ± 5.50	8.30 ± 4.72	5.38 ± 2.40 ^{b***, c*}	<0.01*
CD8+ CD25+ %	8.99 ± 4.81	5.48 ± 2.84 ^{a***}	2.44 ± 0.82 ^{b***, c**}	<0.0001***

Table 5 Immunophenotyping profile in HCC patients before and post- treatment (three and six weeks).

proliferation, activation, and production of granzyme and perforin resulting an inhibition of tumor specific T cells response in HCC patients [22]. Therefore the inability of immune system to recognize liver cancer cell is due to an increase in Treg and impairment of CD4+ T cells function [23].

Moreover, the increased number of T-reg in peripheral blood and tissue of HCC patient could lead to impairment of CD8+ T cells function in HCC patients [15].

Also, the present study revealed that; the treatment with curcumin, piperine and taurine (CPT) caused high significant decrease in IL- 10 level and in contrary, high significant elevation in IFN- γ . while, the treatment led to decrease in TNF- α and TGF- α but not significant. In case of IL- 6 and IL- 8, there were no significant differences due to the previous mentioned treatment. Our finding in the present study is in consistent with previous studies which showed that curcumin reduced Treg cells population as well as IL- 10 and TGF- α in tumor that led to improve the ability of effector T cells to kill tumor cells [24]. In contrary, increase in IL- 10 level by curcumin in rats with hepatoxicity which induced by CCL4 resulting in reduction of liver fibrosis and inflammation [25,26].

Regarding IFN- γ , our results agreed with what have been shown that, Curcumin has ability to up-regulate IFN- γ level leading to an enhanced antitumor immunity [27]. Also, curcumin down-regulates pro-inflammatory cytokines such as IL- 1, IL- 2, IL- 6, and IL- 8 [26].

Moreover, our results agreed with what was reported that taurine combined with curcumin inhibited experimental

References

- Longo V, Gnoni A, Gardini AC, Pisconti S, Licchetta A, et al. (2017) Immunotherapeutic approaches for hepatocellular carcinoma. Oncotarget 8: 33897.
- 2 Han Y, Wu Y, Yang C, Huang J, Guo Y, et al. (2017) Dynamic and specific immune responses against multiple tumor antigens were elicited in patients with hepatocellular carcinoma after cell-based immunotherapy. J Transl Med 15: 1-64.
- 3 Yoo SY, Badrinath N, Woo HY, Heo J (2017) Oncolytic Virus-Based Immunotherapies for Hepatocellular Carcinoma. Mediators Inflamm p: 5198798.
- 4 Kaur N, Kumar M, Dhiman S, Kaur J, Devi M, et al. (2016) In vitro

hepatocarcinogenesis in rat. The same study showed also that; the levels of IL- 2 and IFN- γ in sera of the animals were highly elevated after treatment with curcumin and taurine [28].

Furthermore, our present study showed also that; highly significant increase of CD4+ % and CD8+ % in HCC patients treated with CPT for 3 and 6 weeks compared to untreated (base line) patients. On contrary, CD4+ CD25+ and CD8+ CD25+ % T cells did show significant decrease. These results were in consistent with previous studies showing that, curcumin is an effective agent in restoring population of CD4+ and CD8+ T cells in the tumor microenvironment driving the cytokines toward Th1 (CD4+) type response again [29]. Also, our results agreed with what revealed that curcumin can effectively reduce Treg population (CD4+ CD25+) and level of TGF- β and IL-10 [27,30].

Conclusion

Moreover, our results regarding Immunophenotyping profile of Mononuclear leukocytes of HCC patients after treatment with curcumin, piperine and taurine can be supported by other study showing that taurine treated normal persons could enhance immune function, increased population of naïve B and T cells in secondary lymphoid tissues and these have a protective effect on immune response.

A combination of curcumin, piperine and taurine could be potential promising therapy for those patients suffering from HCC through the modulation of the immune system.

Conflict of Interest

The authors declare that there is no conflict of interest.

antimicrobial activity of spices and medicinal herbs against selected microbes associated with juices. J Chem Pharm Res 8: 301-318.

- 5 Nelson KM, Dahlin JL, Bisson J, Graham J (2017) The essential medicinal chemistry of curcumin. J Med Chem 60: 1620-1637.
- 6 Zheng R, You Z, Jia J, Lin S, Han S, et al. (2016) Curcumin enhances the antitumor effect of ABT-737 *via* activation of the ROS-ASK1-JNK pathway in hepatocellular carcinoma cells. Mol Med Rep 13: 1570-1576.
- 7 Bishnoi M, Chopra K, Rongzhu L, Kulkarni SK (2011) Protective effect of curcumin and its combination with piperine (bioavailability enhancer) against haloperidol-associated neurotoxicity: Cellular and neurochemical evidence. Neurotoxicity Research 20: 215-225.
- 8 Li Y, Li M, Wu S, Tian Y (2015) Combination of curcumin and piperine

prevents formation of gallstones in C57BL6 mice fed on lithogenic diet: Whether NPC1L1/SREBP2 participates in this process?. Lipids in Health and Disease 14: 100.

- 9 Gorgani L, Mohammadi M, Najafpour GD, Nikzad M (2017) Piperinethe bioactive compound of black pepper: From isolation to medicinal formulations. Comprehensive Reviews in Food Science and Food Safety 16:124-40.
- 10 Lak S, Ostadrahimi A, Nagili B, Asghari-Jafarabadi M, Beigzali S, et al. (2015) Anti-inflammatory effect of taurine in burned patients. Adv Pharm Bull 5: 531-536.
- 11 Marcinkiewicz J, Kontny E (2014) Taurine and inflammatory diseases. Amino Acids 46: 7-20.
- 12 Rodella P, Takase LF, Dos-Santos JL, Scarim CB (2017) The effect of taurine on hepatic disorders [Version 1, Awaiting Peer Review].
- 13 Ismail AA (2016) Clinico pathological studies on the chemotherapeutic effect of silymarin and taurine on nnitrosodi ethyl amine induced hepatic cell carcinoma in rats. IJAR 4: 1219- 1230.
- 14 Ma W, Wu L, Zhou F, Hong Z, Yuan Y, et al. (2017) Cell-associated immunotherapy for hepatocellular carcinoma. Cell PhysiolBiochem 41: 609-622.
- 15 Sun L, Xu G, Liao W, Yang H, Xu H, et al. (2017) Clinicopathologic and prognostic significance of regulatory T cells in patients with hepatocellular carcinoma: A meta-analysis. Oncotarget 8: 39658-39672.
- 16 Leonardi GC, Candido S, Cervello M, Nicolosi D, Raiti F, et al. (2012) The tumor microenvironment in hepatocellular carcinoma. International Journal of Oncology 40: 1733-1747.
- 17 Johnson C, Han Y, Hughart N, McCarra J, Alpini G, et al. (2012) Interleukin-6 and its receptor, key players in hepatobiliary inflammation and cancer. Transl Gastrointest Cancer 1: 58-70.
- 18 Fu XT, Dai Z, Song K, Zhang ZJ, Zhou ZJ, et al. (2015) Macrophagesecreted IL-8 induces epithelial-mesenchymal transition in hepatocellular carcinoma cells by activating the JAK2/STAT3/Snail pathway. Int J Oncol 46: 587-96.
- 19 Capece D, Fischietti M, Verzella D, Gaggiano A, Cicciarelli G, et al.

(2013) The inflammatory microenvironment in hepatocellular carcinoma: A pivotal role for tumor-associated macrophages. Biomed Res Int 2: 187204.

- 20 El-Tayeh SF, Hussein TD, El-Houseini ME, Amer MA, El-Sherbini, et al. (2012) Serological biomarkers of hepatocellular carcinoma in Egyptian patients. Dis Markers 32: 255-263.
- 21 Bertino G, Demma S, Ardiri A, Proiti M, Mangia A, et al. (2015) The immune system in hepatocellular carcinoma and potential new immunotherapeutic strategies. Biomed Res Int 20: 731469.
- 22 Breous E, Thimme R (2011) Potential of immunotherapy for hepatocellular carcinoma. J Hepatol 54: 830-834.
- 23 Raufi A, Tirona MT (2017) Prospect of the use of checkpoint inhibitors in hepatocellular cancer treatments. Cancer Manag Res 9: 19-27.
- 24 Abdollahi E, Momtazi AA, Johnston TP, Sahebkar A (2018) Therapeutic effects of curcumin in inflammatory and immune-mediated diseases: A nature-made jack-of-all-trades?. J Cell Physiol 233: 830-848.
- 25 Wu SJ, Tam KW, Tsai YH, Chang CC, Chao JC (2010) Curcumin and saikosaponin a inhibit chemical-induced liver inflammation and fibrosis in rats. Am J Chin Med 38: 99-111.
- 26 Mollazadeh H, Cicero AFG, Blesso CN, Pirro M, Majeed M, et al. (2017) Immune modulation by curcumin: The role of interleukin-10. Crit Rev Food SciNutr 1: 13.
- 27 Bose S, Panda AK, Mukherjee S, Sa G (2015) Curcumin and tumor immune-editing: Resurrecting the immune system. Cell Div 10: 6.
- 28 El-Houseini ME, El-Agoza IA, Sakr MM, El-Malky GM (2017) Novel protective role of curcumin and taurine combination against experimental hepatocarcinogenesis. ExpTher Med 13: 29-36.
- 29 Bhattacharyya S, SakibHossain D, Mohanty S, Sankar-Sen G, Chattopadhyay S, et al. (2010) Curcumin reverses T cell-mediated adaptive immune dysfunctions in tumor-bearing hosts. Cell Mollmmunol 7: 306-315.
- 30 Wang FR, Dong XF, Tong JM, Zhang XM, Zhang Q, et al. (2009) Effects of dietary taurine supplementation on growth performance and immune status in growing Japanese quail (Coturnixcoturnix japonica). Poult Sci 88: 1394-1398.