iMedPub Journals www.imedpub.com 2020

Vol.12 No.6:31

Successful Thrombolysis of Dynamic De Winter's Sign: A Case Report

Abstract

De Winter's T-waves is a rarely reported electrocardiogram (ECG) pattern requiring watchful eyes to recognize it. It was described as static sign until coronary reperfusion. This pattern was on average recorded 1.5 hours after symptom onset. It was considered as à ST-Elevated Myocardial infarction (STEMI) equivalent pattern. We report a dynamic De Winter pattern who attended one hour of the onset of chest pain with rapid ECG changes before reperfusion.

Keywords: De winter sign; Electrocardiography; Myocardial infarction; Thrombolytic therapy; Myocardial reperfusion injury

Received: September 01, 2020; Accepted: September 23, 2020; Published: September 28, 2020

Introduction

De Winter's T-waves is a rarely reported Electrocardiogram (ECG) pattern requiring watchful eyes to recognize it. It was described as static sign until coronary reperfusion [1]. This pattern was on average recorded 1.5 hours after symptom onset [2]. It was considered as a ST-Elevated Myocardial Infarction (STEMI) equivalent pattern [3]. We report a dynamic De Winter pattern who attended one hour of the onset of chest pain with rapid ECG changes before reperfusion.

Case Report

A 62 years-old male presented within one hour after the onset of chest pain with radiation to the neck. He had no medical history. The physical exam found a regular heart rate=65 beats per minute (bpm), blood pressure=120/50 mm Hg, respiratory rate=22 cycles per minute (cpm), oxygen saturation=95% on room air. Pain intensity was evaluated seven on the 0 to 10 analog scale.

Five minutes upon arrival at the emergency department, the 18-leads initial ECG, showed normal sinus rhythm of 66 bpm, narrow QRS complexes (40 ms), a 4 mm upsloping ST depression in the apicolateral leads (V3-V6) followed by tall, symmetrical T waves and an elevation of 1 mm in aVL. ST depression and positive T waves were maximal in V3 lead (Figure 1). Moreover, we noted a 4 mm ST-segment depression at the J point in the inferior leads, 1 mm ST-segment depression in the posterior leads and 1mm ST-elevation in lead aVR. Clinical presentation and first ECG evoked the diagnosis of non ST-segment elevation myocardial infarction (NSTEMI). The patient was given titrated intravenous Ines Sedghiani¹*, Saoussen Khiari¹, Imen Mekki², Badra Bahri¹, Ihsen Zairi³ and Nebiha Borsali-Falfoul¹

- 1 Department of Emergency and Intensive Care, Habib Thameur University Hospital, Faculty of Medicine, University of Tunis, El-Manar, Tunis, Tunisia
- 2 Emergency Department, Charles Nicolles University Hospital, Faculty of Medicine, University of Tunis, El-Manar, Tunis, Tunisia
- 3 Department of Cardiology, Habib Thameur University Hospital, Faculty of Medicine, University of Tunis, El-Manar, Tunis, Tunisia

*Corresponding author: Ines Sedghiani

ines.sedghiani@fmt.utm.tn

Tel: +21699691171

Department of Emergency and Intensive Care, Habib Thameur University Hospital, Faculty of Medicine, University of Tunis, El-Manar, Tunis, Tunisia.

Citation: Sedghiani I, Khiari S, Mekki I, Bahri B, Zairi I, et al. (2020) Successful Thrombolysis of Dynamic De Winter's Sign: A Case Report. Arch Med Vol.12 No.6:31

(I.V.) morphine chlorhydrate, I.V. loading dose of acetyl salicylic acid (250 mg) and oral loading dose of clopidogrel (300 mg). Highsensitivity cardiac troponin (Troponin I Hs) level was of 66.6 ng/L (normal reference for acute coronary syndrome value= 87.5 ng/L).

Eight minutes later, i.e., 73 minutes upon symptoms onset, second ECG revealed ST-segment elevation in the anteroseptal leads (V1-V4) and the high lateral leads (I- aVL). Reciprocal ST Depression was seen in the inferior leads (II, III and aVF) (Figure 2).

As immediate Percutaneous Coronary Intervention (PCI) was not available, patient was treated with streptokinase (I.V. 1.5 million units over 45 minutes). Chest pain disappeared and ECG showed decreased ST elevation to 2 mm at 90 minutes post streptokinase infusion (Figure 3).

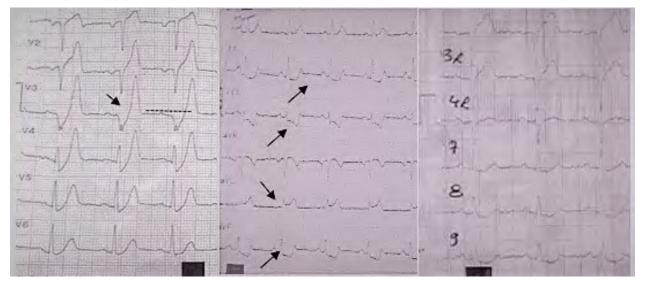

Figure 1 Initial 18-lead electrocardiogram, 5 minutes upon arrival at the emergency department: 4 mm upsloping ST depression in the apicolateral leads (V3-V6) followed by tall, symmetrical T waves; ST-segment depression in the inferior leads; 1 mm ST-elevation in lead aVR and aVL, 1 mm ST-segment depression in the posterior leads.

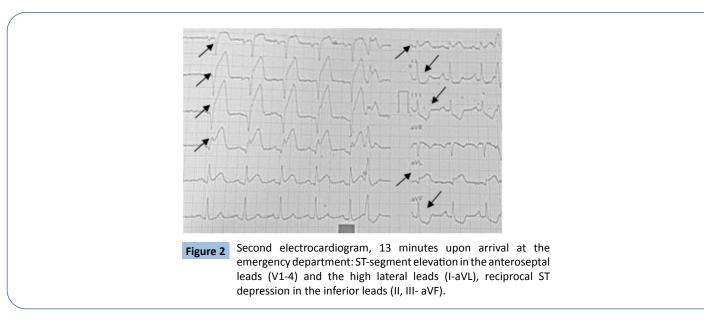

Acute anterior ST elevation myocardial infarction diagnosis with successful thrombolysis was retained. Cardiac biomarker levels peaked at 48 hours (Troponin I Hs= 41956 ng/L). Patient was diagnosed for dyslipidemia with elevated low-density lipoprotein cholesterol of 1.7 g/L (normal=1-1.5 g/L) and high total cholesterol of 2.3 g/L (normal=1.3-2 g/L).

On day 2, echocardiography has showed ischemic cardiomyopathy with left ventricle ejection fraction of 40%. Angiography with PCI performed 72 hours later, noted a tight stenosis in the proximal and middle segment of Left Anterior Descending artery (LAD). The lesion was treated with drug eluting stent. The patient was discharged from hospital on day 5.

Discussion

In 2008, the De Winter ECG pattern was initially described in 2%

of patients with anterior myocardial infarction [1]. ECG features show typically a 1- to 3-mm upsloping ST-segment depression at the J point in leads V1 to V6 followed by tall, positive symmetrical T waves [1] with a 1- to 2-mm ST-elevation in lead aVR in most patients [1,2]. It's considered STEMI equivalent [4,5] and has been observed as a static pattern without evolution to STEMI [6]. Only few cases reported dynamic ECG evolvement and modifications may go in the change of De Winter T waves from [7] or into STelevation [8]. In a recent review, analyzing ECGs of 70 patients, evolvement into STEMI was assessed in two cases after PCI [2].

Although there are few related cases, De Winter sign was often described in male with a mean age of 53 ± 13 years [2]. There has often been no cardiovascular risk predisposing clinical profile. Our patient had age, sex and dyslipidemia as coronary atherosclerosis risk factors. De Winter sign was recorded 1.5 hours after symptom

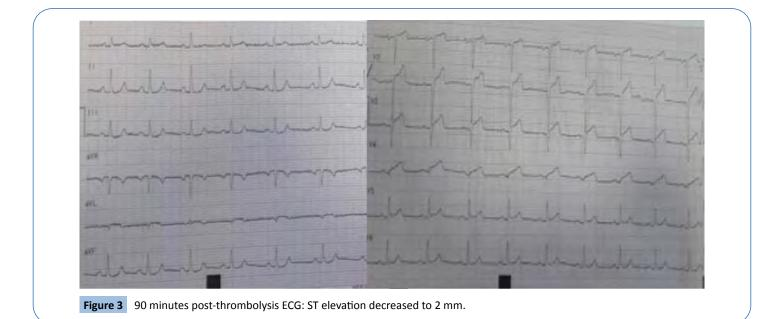

onset [1,2] and persist for hours until coronary reperfusion or aggressive antiplatelet therapy [8]. In our case, De Winter patterns were noted on admission, 65 minutes after chest pain onset. ECG modifications were notified within 73 minutes upon symptoms onset. This ECG change may reflect the time of the complete coronary artery occlusion.

Electrophysiological mechanisms of ECG modifications are unclear. ST depression is related to transmembrane potential gradient. As subendocardial ischemia progressed to full-thickness transmural ischemia, epicardial ST depression gradually increased and ST elevation took place over the ischemic region [9].

ST depression was maximal in V2 lead and evocated an acute LAD disease. In fact, LAD was the main reported culprit artery [10]. While, De winter sign may occur with the others coronary arteries such as first diagonal branch [11], marginal artery [12], right coronary artery [13]. Evolvement of the De winter sign into STEMI was reported only with the LAD lesion particularly before reperfusion [2]. The severe lesion stenosis of LAD may explain the evolvement into ST elevation even before coronary reperfusion. De Winter ECG pattern should indicate an emergency coronary revascularization [10,11].

We have indicated fibrinolysis at appearance of ST elevation with

References

- 1 De Winter RJ, Verouden NJ, Wellens HJ, Wilde AA (2008) Interventional Cardiology Group of the Academic Medical Center. A new ECG sign of proximal LAD occlusion. N Engl J Med 359: 2071-2073.
- 2 Zhan ZQ, Li Y, Han LH, Nikus KC, Birnbaum Y, et al. (2020) The de Winter ECG pattern: Distribution and morphology of ST depression. Ann Noninvasive Electrocardiol 25: e12783.
- 3 Verouden NJ, Koch KT, Peters RJ, Henriques JP, Baan J, et al. (2009) Persistent precordial "hyperacute" T-waves signify proximal left anterior descending artery occlusion. Heart 95: 1701-1706.

successful outcome. The main question remains if it was safe to administer thrombolytic therapy to the patients with De Winter ECG pattern. The opinions were different in the literature. Rao et al. [14] had considered their De Winter cases at high mortality risk and administered thrombolytic therapy to the two patients with successful outcomes. Therefore, Deng et al. [15] justified his disappointment by the lack of consensus on whether thrombolytic therapy can be used for the treatment of De Winter syndrome and considered this sign related to coronary artery spasm. We cannot consider De Winter sign atypical STEMI presentation but we have to consider it at high risk of development of extensive myocardial infarction and death. In our case, we have not initially detected STEMI, but it seemed more careful to indicate reperfusion even before evolvement into STEMI. While thrombolysis reperfusion was rapid, myocardial damage was considerable as shown by troponin high level and left ventricle ejection fraction. It seemed urgent to indicate primary percutaneous coronary intervention.

Archives of Medicine

ISSN 1989-5216

Conclusion

De Winter syndrome may be an early and dynamic ECG pattern in the development of acute STEMI. Therefore, repeated ECG must be the rule in patients with acute coronary syndrome. However, there is a real benefit if reperfusion is precociously indicated.

- 4 Mahajan K, Batra A, Gupta A (2018) de Winter sign-A STEMI Equivalent. Indian Heart J 70(5):761-764.
- 5 De Winter RW, Adams R, Verouden NJ (2016) de Winter RJ. Precordial junctional ST-segment depression with tall symmetric T-waves signifying proximal LAD occlusion, case reports of STEMI equivalence. J Electrocardiol 49: 76-80.
- 6 Morris NP, Body R (2017) The De Winter ECG pattern: morphology and accuracy for diagnosing acute coronary occlusion: systematic review. Eur J Emerg Med 24: 236-242.
- 7 Goebel M, Bledsoe J, Orford JL, Mattu A, Brady WJ (2014) A new ST-segment elevation myocardial infarction equivalent pattern?

Prominent T wave and J-point depression in the precordial leads associated with ST-segment elevation in lead aVr. Am J Emerg Med 32: 287.

- 8 He DM, Liu ZH, Wang XG, Jiang YM, Zhang Y, et al. (2020) de Winter syndrome and dynamic ECG evolvement. QJM 113: 280-282.
- 9 Rodríguez B, Trayanova N, Noble D (2006) Modeling cardiac ischemia. Ann N Y Acad Sci 1080: 395-414.
- 10 Qayyum H, Hemaya S, Squires J, Adam Z (2018) Recognising the de Winter ECG pattern - A time critical electrocardiographic diagnosis in the Emergency Department. J Electrocardiol 51: 392-395.
- 11 Lin YY, Wen YD, Wu GL, Xu XD (2019) De Winter syndrome and STsegment elevation myocardial infarction can evolve into one another: Report of two cases. World J Clin Cases 7: 3296-3302.

12 Xu W, Zou H, Huang S (2019) Junctional ST-depression and tall symmetrical T-waves with an obtuse marginal artery occlusion: A case report. J Electrocardiol 54: 40-42.

Archives of Medicine

ISSN 1989-5216

- 13 Karna S, Chourasiya M, Chaudhari T, Bakrenia S, Patel U (2019) De Winter Sign in Inferior Leads: A Rare Presentation. Heart Views 20: 25-27.
- 14 Rao MY, Wang YL, Zhang GR, Zhang Y, Liu T, et al. (2018) Thrombolytic therapy to the patients with de Winter electrocardiographic pattern, is it right?. QJM 111: 125-127.
- 15 Deng B, Liu WH, Song YZ (2019) Thrombolytic therapy to the patients with de Winter electrocardiographic pattern, not right. QJM 112: 241-242.